

Case Report



Molecular and Pathological Diagnosis of Mixed *Rhizopus microsporus* and *Klebsiella pneumoniae* Infections in a Russian shepherd Dog

Emmanuel Vandi Tizhe^{1*}, Pam Dachung Luka², Benschak John Audu², James Satvil Dalis³, Arthur Obinna Oragwa³, Asinamai Athliamai Bitrus³, Ussa Delia Tizhe⁴, Lucius Chidiebere Imoh⁵, Anvou Rachel Dalyop², Victoria Isioma Ifende², Chidiebere Uchendu⁶, Polycarp Tanko¹, Deborah Maigawu Buba¹, George Yilzem Gurumyen¹, Idris Ayodeji Azeez⁷, Charibu Hurdison Dishon⁸, Peace Ochai⁸, and Ikechukwu Onyebuchi Igbokwe⁹

¹Department of Veterinary Pathology, Faculty of Veterinary Medicine, University of Jos, Jos, Plateau State, Nigeria

²National Veterinary Research Institute, Vom, Plateau State, Nigeria

³Department of Veterinary Microbiology, Faculty of Veterinary Medicine, University of Jos, Jos, Plateau State, Nigeria

⁴Department of Veterinary Medicine, Faculty of Veterinary Medicine, Ahmadu Bello University, Zaria, Kaduna State, Nigeria

⁵Department of Chemical Pathology, Faculty of Basic Clinical Sciences, University of Jos, Jos, Plateau State, Nigeria

⁶Department of Veterinary Pharmacology and Toxicology, Faculty of Veterinary Medicine, University of Jos, Jos, Plateau State, Nigeria

⁷Department of Veterinary Anatomy, Faculty of Veterinary Medicine, University of Jos, Jos, Plateau State, Nigeria

⁸Faculty of Veterinary Medicine, University of Jos, P.M.B. 2028, Jos, Plateau State, Nigeria

⁹Department of Veterinary Pathology, Faculty of Veterinary Medicine, University of Maiduguri, Maiduguri, Borno State, Nigeria

* **Corresponding author:** Emmanuel Vandi Tizhe, Department of Veterinary Pathology, Faculty of Veterinary Medicine, University of Jos, Jos, Plateau State, Nigeria. Email: tizhee@unijos.edu.ng

ARTICLE INFO

Article History:

Received: 07/10/2025

Revised: 10/11/2025

Accepted: 03/12/2025

Published: 29/12/2025



Keywords:

Aflatoxicosis

Dog

Klebsiella pneumoniae

Rhizopus microsporus

Russian shepherd

ABSTRACT

Introduction: Laboratory investigations are essential for diagnosing and managing diseases. The present study aimed to detect *Rhizopus microsporus* (*R. microsporus*) and *Klebsiella pneumoniae* (*K. pneumoniae*) in a Russian shepherd dog using molecular, gross, and histopathology methods to confirm the disease entity in the clinical setting following treatment failure.

Case report: A 4-month-old female Russian shepherd dog weighing 16 kilograms was presented to the Veterinary Teaching Hospital, University of Jos, Nigeria, with signs of haematuria, melena, ascites, and anorexia. The dog exhibited severe icterus in its mucous membranes with ascites. Blood samples were collected for parasitological and haematological examinations. Haematological evaluations revealed mild leukopenia and a mild babesiosis, which was effectively treated before the dog died. Immediate therapy was started using imidocarb, ceftriaxone, furosemide, lactated Ringer's solution, B-complex, iron dextran, and piroxicam. Despite initial therapy, the dog died five weeks after treatment. In post-mortem examination, samples from the lung, heart, liver, kidney, and spleen were collected and fixed in neutral buffered formalin 10% and prepared for histological evaluation. The non-formalinized samples of liver and lung were processed for both bacteriology and mycology assessments. To determine the presence of mycotoxins, a urine sample was obtained. Aflatoxin B1 was also detected in the urine at a concentration of 10,000 ng/mL. Generalized icterus, pulmonary congestion, cardiomegaly, splenomegaly, multifocal nodular lesions on the liver, severe intestinal haemorrhages, and ascites were the gross lesions observed. *Rhizopus microsporus* and *K. pneumoniae* were detected in microbial cultures of liver and lung samples. The present findings were further supported by PCR and gene sequencing. These strains were genetically related, clustering with Asian strains on the phylogenetic trees.

Conclusion: The present study illustrated challenges in the clinical diagnosis of uncommon mixed microbial infections in veterinary practice, where laboratory diagnosis, after post-mortem examination, was essential in the diagnosis of aflatoxicosis along with systemic *R. microsporus* and *K. pneumoniae* infections, which caused nodular hepatopathy, toxic nephropathy, myocardial necrosis, and interstitial pneumonia.

1. Introduction

Infectious diseases, infertility and reproductive abnormalities, metabolic disorders, and dietary imbalances

pose a persistent threat to animal health and productivity¹. Throughout the twentieth century, laboratory-based

Cite this paper as: Tizhe EV, Luka PD, Audu BJ, Dalis JS, Oragwa AO, Bitrus AA, Tizhe UD, Imoh LC, Dalyop AR, Ifende VI, Uchendu C, Tanko P, Buba DM, Gurumyen GY, Azeez IA, Dishon CH, Bulus SS, Ochai P, Dantayi JR, Abalaka SE, Igbokwe IO, and Akpavie SO. Molecular and Pathological Diagnosis of Mixed *Rhizopus microsporus* and *Klebsiella pneumoniae* Infections in a Russian shepherd dog. 2025; 4(4): 74-84. DOI: 10.58803/jvpp.v4i4.75



The Author(s). Published by Rovedar. This is an open-access article distributed under the terms of the Creative Commons Attribution License (<http://creativecommons.org/licenses/by/4.0/>), which permits unrestricted use, distribution, and reproduction in any medium, provided the original work is properly cited.

diagnosis has become more common¹. Laboratory-assisted diagnosis has always been directly impacted by developments in chemical, biochemical, biophysical, molecular, and cell biology concepts and techniques, along with bio, nano, and instrumentation technologies¹. Infectious disease incidence is rising, disease-resistant pathogens are emerging, and the dynamics of already-existing pathogens are changing in different parts of the world due to evolutionary forces, shifting climate and weather patterns, high-density animal production operations, and agricultural practices¹. Depending on the type of disease or infection to be diagnosed, several diagnostic principles and techniques are employed. The process of analyzing clinical diseases in an animal involves taking a detailed history, performing a physical examination, evaluating clinical signs and symptoms, and using specialized laboratory diagnostic analysis¹.

Rhizopus microsporus (*R. microsporus*) is an opportunistic fungus that belongs to the order mucorales^{2,3}. It is widespread and may be found on plants, soil, and food^{1,2}. *Rhizopus microsporus* infections can occur through ingestion, inhalation, or spore deposition on wounds or sensitive mucous membranes⁴⁻⁶. The main risk factor for *R. microsporus* infection in humans and animals is immunosuppression, particularly in those with ketoacidosis, neutropenia, and corticoids⁴⁻⁶. It has been shown that *R. microsporus* invades and grows inside blood vessel walls and lumens, causing thromboembolism that results in ischemia and tissue necrosis⁴⁻⁶. Rhizoxins are pharmacologically potent, active metabolites with effective anticancer activity⁷ that are produced by all four strains of *R. microsporus*. Nevertheless, two cyclic peptides known as rhizonins A and B, which are mycotoxins with significant hepatotoxic potential, have been discovered to be produced by all four strains of *R. microsporus*^{8,9}. Rhino-orbital-cerebral, pulmonary, cutaneous, gastrointestinal, and disseminated forms are the main clinical manifestations of *R. microsporus* infection¹⁰. Rhino-orbital-cerebral, pulmonary, and disseminated infections are the most prevalent types of *R. microsporus* infections and have been linked to significant death rates ranging from 78% to 100% in humans, especially immunocompromised patients¹⁰. Clinical signs and the isolation of the causative agent in appropriate mycological media can be used to identify *R. microsporus* infections¹¹⁻¹³. The internal transcribed spacer (ITS) sections of the ribosomal RNA (rRNA) gene were identified macroscopically and microscopically, as well as by polymerase chain reaction (PCR) and sequencing for molecular diagnosis of *R. microsporus*¹⁴.

Gram-negative, facultatively anaerobic *Klebsiella pneumoniae* (*K. pneumoniae*) is a frequently encountered opportunistic bacterium¹⁵. *Klebsiella pneumoniae* has been established to be a minor intestinal commensal, which rarely causes enteric disease¹⁶. However, *K. pneumoniae* has been established to cause pneumonia and urinary tract infections in dogs¹⁶. *Klebsiella pneumoniae* can be

diagnosed based on morphological characteristics on bacteriological media such as treptose sugar agar, blood agar, and McConkey agar¹⁵, and lesions presented in affected organs, such as congestion and interstitial pneumonia^{17,18}.

Aflatoxin B1 is a potent hepatotoxic mycotoxin produced by fungal growth (*Aspergillus spp.*) in cereals and legumes used in preparing dry dog feeds^{19,20}. Clinical cases of canine aflatoxicosis associated with liver damage have been reported²¹. Dog feeds contaminated with aflatoxin are sold in the dog feed market in Ibadan, Nigeria¹⁹. Case studies of aflatoxin-intoxicated dogs are available in Ibadan, Nigeria, causing toxic hepatopathy with fibrosis and ascites^{22,23}. This highlights the local incidence of canine aflatoxicosis, which has been previously reported in other parts of the world^{21,24-26}. The exposure to aflatoxin weakens the dogs' immune system and increases the susceptibility to opportunistic infections^{27,28}.

Reports of concurrent aflatoxicosis with systemic *R. microsporus* and *K. pneumoniae* co-infections are rare. Therefore, the present study aimed to describe a rare case of aflatoxicosis with systemic *R. microsporus* and *K. pneumoniae* co-infections, including its clinical signs, pathological findings, and laboratory diagnostic methods.

2. Case report

2.1. History and clinical presentation

A 4-month-old female Russian Shepherd dog, weighing 16 kg, was presented to the Veterinary Teaching Hospital, University of Jos, Jos, Plateau State, Nigeria, on December 22, 2022. The study was conducted after obtaining ethical clearance from the University of Jos Ethical Committee on Animal Care and Use. Main complaints at presentation were haematuria, melena, ascites, and anorexia. Physical examination revealed severe icterus on both ocular and oral mucous membranes, and the bitch lost weight. The dog was initially diagnosed with babesiosis based on a thin blood smear. The dog was treated with 120 mg of Imidocarb (5 mg/kg; CEVA®, France) administered subcutaneously once during the 7-day treatment period. Additionally, 5 mL of ceftriaxone (100 mg/mL; Arya Intracuticals PVT LTD, India) was given intravenously for four days, 4 mL of furosemide (10 mg/mL; NELB, Nigeria) intravenously for three days, and 100 mL of lactated Ringer's solution (Fidson HealthCare PLC, Nigeria) intravenously with 2 mL of B-complex (Jubaili, Dubai) was administered for two days out of seven. Iron dextran (100 mg/mL; Jubaili, Dubai), 3 mL intramuscularly, was given for three days, and piroxicam (20 mg/mL; A-Nwaeze Pharmaceutical Co., Ltd., China), at 0.3 mg/kg intramuscularly, was injected for three days^{29,30}. During the second visit in January 2023, no presence of *Babesia* sp. was detected following a thin blood smear evaluation. However, signs of severe icterus, melena, and ascites persisted. The female dog died on January 28, 2023, and was submitted for a post-mortem examination.

2.2. Sampling

At the second presentation to the Veterinary Teaching Hospital, University of Jos, Jos, Plateau State, Nigeria, the haematological analysis of whole blood, including red blood cells, packed cell volume, hemoglobin, total white blood cells, segmented neutrophils, band neutrophils, lymphocytes, eosinophils, monocytes and basophils from the Russian shepherd bitch was performed using a Sysmex automated haematology analyser (KX-21, Japan). The blood sample was collected according to the method outlined by Shabir et al.³¹. The differential leucocyte counts were performed using a cell counter and viewed under an Olympus light microscope (Shinjuku-ku, Tokyo, Japan) at 1000x magnification with oil immersion after staining the thin blood smear with Giemsa stain (Sigma-Aldrich, Germany).

2.3. Post-mortem examination

Following the physical inspection, the carcass of the Russian shepherd bitch underwent a rigorous post-mortem examination. With timely sample collection, lesions observed on the trachea, lungs, heart, spleen, liver, and intestines were adequately documented. At the Microbiology Laboratory Unit of the Veterinary Teaching Hospital, University of Jos, Jos, Plateau State, Nigeria, samples of the liver and lungs were subjected to microbiological analyses. The samples were preserved in deep freezer at -20°C for 24 hours before culture. The post-mortem examination was done according to the method outlined by Igbokwe³².

2.3.1. Isolation and characterization of *Rhizopus* sp.

Swabs from liver tissue samples were inoculated on Sabouraud dextrose agar (SDA; Titan biotech, India) and incubated at 25°C for five days. The fungal isolates were morphologically characterized via the observation of the colour of the front and a rare view of the plate²². Isolates were characterized microscopically by staining with Lactophenol cotton blue (Himedia Laboratories, India) and viewed at magnifications of 100x, 400x, and 1000x (using oil immersion) on an Olympus light microscope (Shinjuku-ku, Tokyo, Japan) to assess hyphal and conidial characteristics, according to the method described by Abomuhaid³³.

2.3.2. Isolation and characterization of *Klebsiella* sp.

The lung samples were inoculated onto McConkey (Sigma-Aldrich, Germany) and 5% sheep blood agar (Himedia, India) by streaking and incubating aerobically for 24 hours at 37°C. Isolate was characterized macroscopically using parameters such as colour, colony size, consistency/texture, margin, and elevation³⁴. Microscopy of the isolate was performed using Gram staining and observation with an oil immersion objective (1000x) to examine cellular characteristics, including Gram reaction, shape, and cell arrangement. Based on colonial morphology and microscopic features, the isolate was subjected to selected biochemical tests, including catalase, oxidase, indole, citrate, and triple sugar iron (TSI) tests, for confirmation according to the method described by Rawy et al.³⁴.

2.4. Polymerase chain reaction evaluation for *Rhizopus microsporus*

The fungal isolate's DNA was extracted using QIAamp DNA mini kit (Qiagen, Hilden, Germany) according to the manufacturer's specifications. Both negative and positive controls were included in the study, of which the negative control was distilled water, while the positive control was a known *R. microsporus* strain P2 sample. The extract was then amplified using the PCR technique with the following primer pair, including ITS-1 (5'-TCCGTAGGTGAACCTGCGG-3') Forward³⁵ and ITS-4 (5' TCCTCCGCTTATTGATATGC-3') reverse³⁵, which targeted the ITS rDNA. The cycling conditions was carried out according to the Woo et al.³⁵ with slight modifications. The conditions included an initial denaturation at 95°C for two minutes, followed by 35 cycles of denaturation at 95°C for one minute, annealing at 55°C for one minute and extension at 72°C for two minutes. This was followed by a final extension at 72°C for 10 minutes, after which the reaction was held at 4°C until terminated. The amplicon was further resolved on a 1.5% agarose gel stained with ethidium bromide and visualized using the Chemi Genius gel imaging system (Syngene, USA).

2.5. Polymerase chain reaction evaluation for *Klebsiella pneumoniae*

The DNA of the bacterial isolate obtained from the lung samples was also extracted using the QIAamp DNA Mini Kit (Qiagen, Hilden, Germany) according to the manufacturer's instructions for conventional PCR. Both negative and positive controls were included in the study. The negative control was distilled water, and the positive control was a known positive *Klebsiella* sp. sample from previous cultures diagnosed as *Klebsiella* sp. Forward KLEB-F 5'-GTAATGTCTGGGAAGTCC-3' and reverse KLEB-R 3'-CCACCTTCCTCCAGTTTATC-5' primers³⁶ of 16s *Klebsiella* species were used for the PCR amplification. The cycling conditions were as reported by Arenas et al.³⁶ with some modifications. The initial denaturation was for one minute at 94°C, then 40 cycles of denaturation at 94°C for one minute, annealing at 56°C for one minute, and extension at 72°C for one minute. This was followed by a final extension at 72°C for three minutes, after which the reaction was held at 4°C until termination. The amplicons were also resolved on a 1% agarose gel stained with ethidium bromide and visualized using a Chemi Genius gel imaging system (Syngene, USA).

2.6. Sequencing *Rhizopus microsporus* and *Klebsiella pneumoniae*

The positive amplicons of *R. microsporus* and *K. pneumoniae* were shipped to LGC Genomics Germany (GmbH) for Sanger sequencing using the respective primers. The sequence data were later edited using BioEdit software³⁷ and identified using the BLASTn tool. Reference sequences were downloaded from GenBank and used together with the sequences from this study for the respective phylogenetic analyses. Specifically, the CLUSTAL W program of MEGA version 11 software³⁸ was used for multiple alignment of the *R. microsporus* and *K. pneumoniae* sequences, respectively, at default settings. The respective phylogenetic trees were then constructed using the

maximum likelihood method of MEGA 11 and Kimura-2 parameter model³⁹ with 1000 bootstrap replicates.

2.7. Determination of aflatoxin B1 concentration

Aflatoxin B1 determination via the aflatoxin M1 metabolite by enzyme-linked immunosorbent assay (ELISA) was carried out on the urine sample obtained from the bladder during post-mortem examination. Urine aflatoxin M1 level was analysed using the Helica® aflatoxin M1 ELISA kit (Helica® Santa Ana, CA, USA) on STAT FAX 4200 ELISA reader (Awareness Technology Inc., USA) according to the manufacturer's instructions as follows.

The urine samples were diluted 1:20 with distilled water. Before use, all reagents were kept at room temperature. The PBS-T powder packet was reconstituted to prepare the wash buffer by washing out its contents with a gentle stream of distilled water into a 1L container. For each standard and sample tested, a single mixing well was used. Each reagent was mixed by swirling the reagent bottle before use. 200 µL of the conjugate was dispensed into each dilution well. Using a fresh pipette tip for each, 100 µL aliquots of each standard were dispensed and diluted with the urine sample to the appropriate dilution well containing conjugate. The standard, urine sample, and the conjugate were mixed by priming the pipettor at least three times. The location of each standard and sample was recorded throughout the test. Using a new pipette tip for each transfer, 100 µL from each dilution well was transferred to the corresponding antibody-coated microtiter well. The antibody-coated microtiter wells, each diluted 1:100 in dilution buffer, were incubated at room temperature for 15 minutes. Contents from the microwells were poured into a discard basin. Each microwell was filled with PBS-T wash buffer, and the contents were decanted into a discard basin. The wash was repeated a total of five times. The microwells were tapped face down onto a layer of absorbent towels to eliminate any residual buffer. The required amount of substrate reagent (120 µL /strip/well) was measured and dispensed into a separate container. To each microwell, 100 µL of the substrate reagent was added, and the mixture was incubated at room temperature for five minutes, with the lid covered to prevent exposure to direct light. Next, 100 µL of stop solution was introduced in the same order as the substrate solution. The optical density (OD) of each microwell was measured using a microtiter plate reader at 450 nm, and the aflatoxin B1 concentration was determined from the calibration curve of the standard solutions.

2.8. Histopathological evaluation

The lung, heart, liver, spleen, and kidney samples were fixed in 10% neutral-buffered formalin (BDH Chemicals Ltd., Poole, England). The samples were thereafter processed by dehydration in graded methanol (70%, 80%, 95% and 100%), cleared using xylene, impregnated in bakers that contained paraffin wax incubated in vacuum oven at 60°C, embedded in plastic embedding rings, sectioned at 5 µm using a microtome, deparaffinized with xylene, rehydrated in graded concentrations of alcohol (100%, 95%, 80% and 70%) stained with haematoxylin and eosin (H&E; BDH Chemicals LTD Poole, England) and examined using a light microscope according to the method outlined by Baker et al.⁴⁰.

3. Results

The mixed infection in the present study was initially diagnosed as babesiosis and septicaemia, warranting treatment with medicines against *Babesia* and bacterial infections. There was no parasitaemia, and the erythrogram did not indicate anaemia. The icterus was not due to an acute haemolytic disease, but associated with the patient's hepatic condition. When the dog died after treatment failure, and *K. pneumoniae* was isolated from the post-mortem sample, it implied the bacterium was resistant to the antibiotic used. Both infections continued to invade the tissues until several organs were affected, and death occurred.

3.1. Haematology

The haematological evaluations revealed a normal erythrogram; however, the leucogram showed a mild leucopenia (Table 1).

3.2. Gross pathology

At post-mortem, physical examination revealed severe emaciation and icterus of the ocular and oral mucous membranes. Upon opening the carcass, generalized icterus was observed. There was severe congestion of both lungs with marked frothy exudates within the trachea (Figure 1). Severe cardiomegaly (Figure 2) and moderate splenomegaly (Figure 3) were observed. Severe generalized nodular lesions were observed on the liver (Figure 4). The intestines were ballooned with severe serosal and mucosal haemorrhages, and severe ascites (1.5 litres) of yellowish fluid was recovered from the abdominal cavity (Figure 5).

Table 1. Haematological parameters of a Russian shepherd bitch diagnosed with mixed infections of *Rhizopus microsporus* and *Klebsiella pneumoniae*

Haematological parameter	Patient value	Reference value
Red blood cell ($\times 10^{12}/L$)	6.9	4.95-7.87
Packed cell volume (%)	45	35-57
Hemoglobin (g/dL)	12.3	11.9-18.9
Total white blood cell count ($\times 10^9/L$)	4.400	5.0-14.1
Segmented neutrophils ($\times 10^9/L$)	3.476	2.9-12.0
Band neutrophils ($\times 10^9/L$)	0.132	0-0.45
Lymphocytes ($\times 10^9/L$)	0.704	0.4-2.9
Eosinophils ($\times 10^9/L$)	0.044	0-1.3
Monocytes ($\times 10^9/L$)	0.044	0-1.4
Basophils ($\times 10^9/L$)	-	0-0.14

Reference values are according to the MSD Veterinary Manual⁴¹

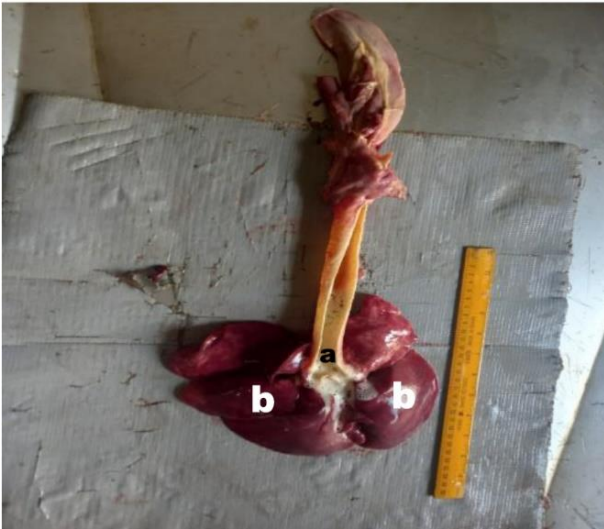

Figure 1. Tongue, trachea, and lungs of a 4-month-old Russian shepherd bitch diagnosed with mixed infection of *Rhizopus microsporus* and *Klebsiella pneumoniae*. **a:** Marked frothy exudates within the trachea, **b:** Severe congestion in both lungs

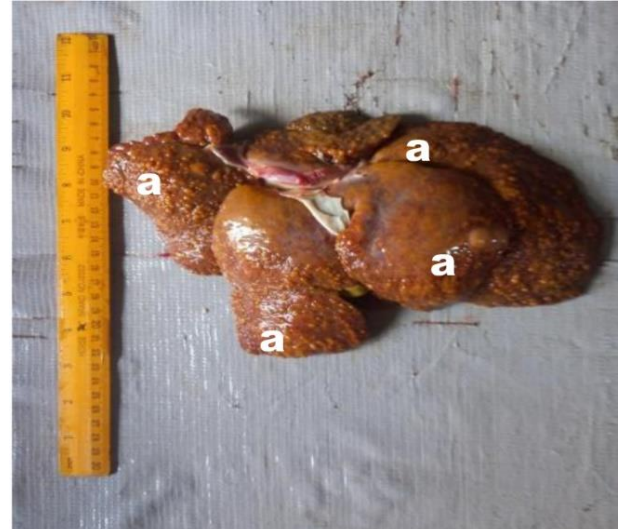

Figure 4. The liver of a 4-month-old Russian shepherd bitch diagnosed with mixed infections of *Rhizopus microsporus* and *Klebsiella pneumoniae*. **a:** Severe icteric and generalized nodules



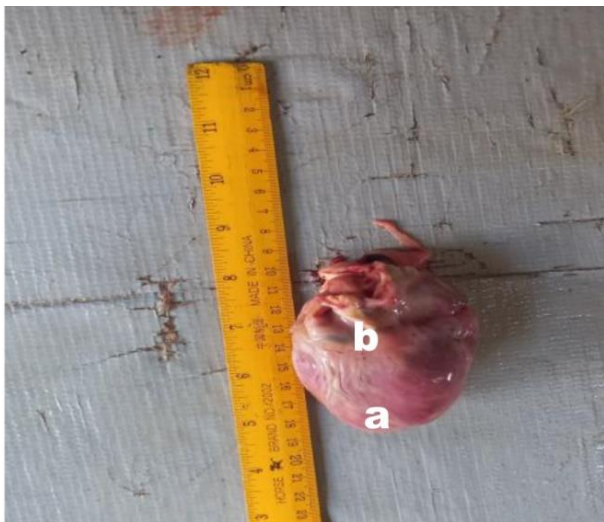

Figure 2. The heart of a 4-month-old Russian shepherd bitch diagnosed with mixed infections of *Rhizopus microsporus* and *Klebsiella pneumoniae*. **a:** Severe cardiomegaly, **b:** Marked serous atrophy of fat

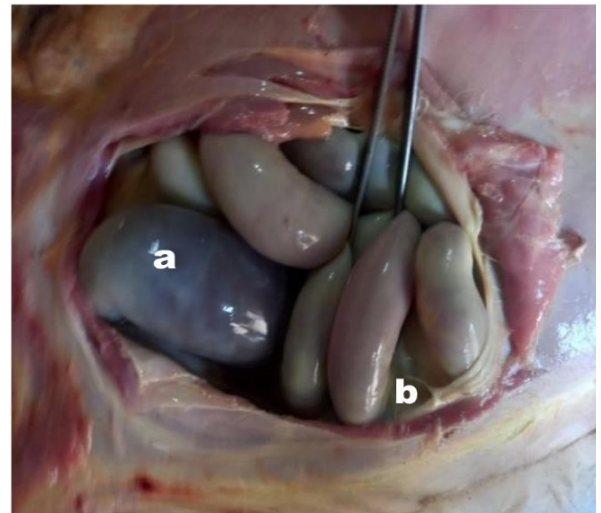

Figure 5. Intestines of a 4-month-old Russian shepherd bitch diagnosed with mixed infections of *Rhizopus microsporus* and *Klebsiella pneumoniae*. **a:** Moderate ballooned intestines with severe serosal haemorrhage, **b:** Marked severe yellowish ascitic fluid



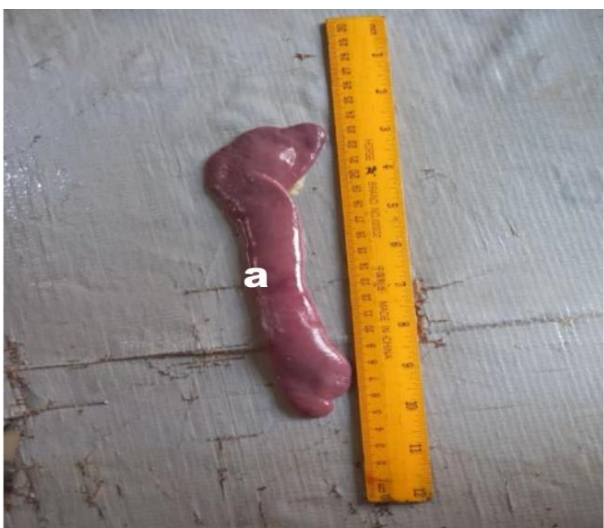

Figure 3. The spleen of a 4-month-old Russian shepherd bitch diagnosed with mixed infection of *Rhizopus microsporus* and *Klebsiella pneumoniae*. **a:** Moderate splenomegaly

3.3. Cultural and molecular identification of *Rhizopus* species

Culture plate of SDA inoculated with liver sample of the Russian shepherd bitch showing light-gray growth after incubation at room temperature for seven days (Figure 6). Sporangiophore with sporangiospores, columella with branching hyphae without cross walls, and rhizoids were observed microscopically in the morphology of *R. microsporus* (Figure 7). The gel electrophoresis results for *R. microsporus* in the present study, using ITS primers, showed a positive band at 750 bp for the positive sample (Figure 8). The phylogenetic tree obtained from the sequencing of *R. microsporus* in the present study (accession number PQ208715) is presented in Figure 9.

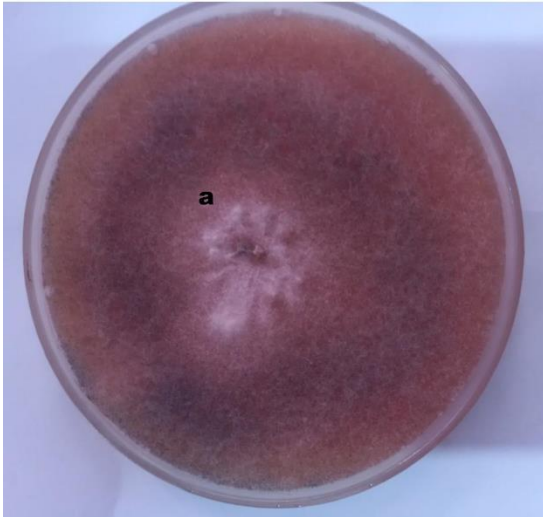

Figure 6. Culture plate inoculated with the liver sample of a 4-month-old Russian shepherd bitch diagnosed with mixed microbial infections of *Rhizopus microsporus* and *Klebsiella pneumoniae*. **a:** Light-grey color on Sabouraud dextrose agar after 7 days, identified as *Rhizopus microsporus*.

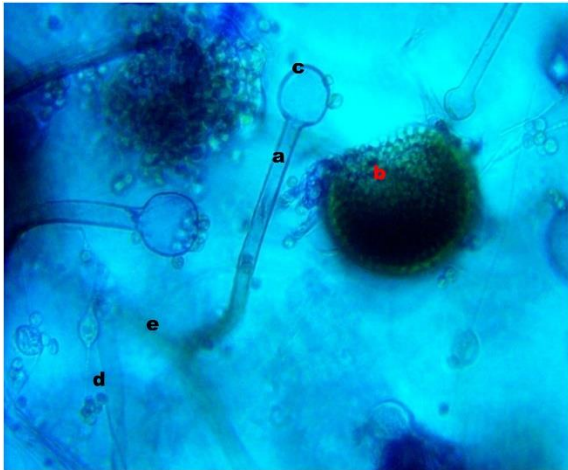

Figure 7. Morphology of *Rhizopus microsporus* isolated from the liver of a 4-month-old Russian shepherd bitch. **a:** Sporangiphore, **b:** Sporangiospores, **c:** Columella, **d:** Branching hyphae devoid of cross walls, and **e:** Rhizoid. , Lactophenol cotton blue stain, 1000x.

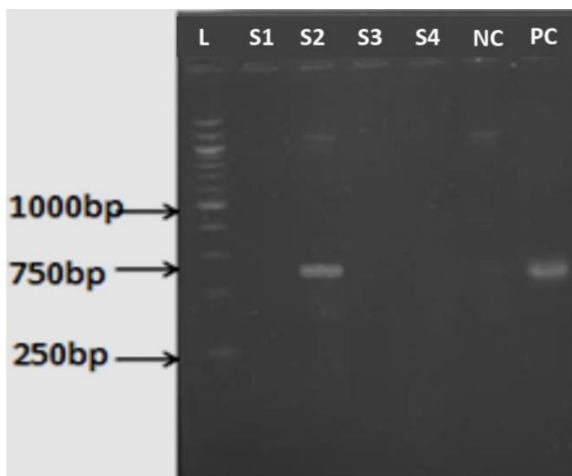

Figure 8. Gel image showing the resolution of *Rhizopus microsporus* DNA amplified using ITS primers. Sample 2 (S2): positive at 750 bp, S1, S3, S4: Negative. L: Ladder, NC: Negative control, PC: Positive control

Figure 9. Phylogenetic analysis using the sequence *Rhizopus microsporus* PQ208715. Maximum likelihood phylogenetic tree showing the relationship between the *Rhizopus microsporus* isolate found in the present study and the GenBank reference strains based on the nucleotide sequences of the 750 bp-ITS region of their rRNA gene. The isolate reported in the present study is indicated with a solid red circle.

3.4. Cultural and molecular identification of *Klebsiella* sp.

The *K. pneumoniae*, after culture from the lung sample of a 4-month-old Russian shepherd bitch, showed creamy growth on a blood agar culture plate without any hemolysis (Figure 10) and numerous Gram-negative bacilli that were sampled from the lung, as shown in Figure 11. The PCR result for the *K. pneumoniae* isolate indicated a positive result at 1070 bp on the base pair ladder (Figure 12). The phylogenetic tree for *K. pneumoniae* in the present study, with accession number PQ152238, is presented in Figure 13.

3.5. Aflatoxin B1 concentration

The aflatoxin B1 level was assessed using the aflatoxin M1 metabolite through ELISA on a urine sample obtained from the bladder of the Russian shepherd bitch at post-mortem examination. The result obtained was 10,000 ng/mL.



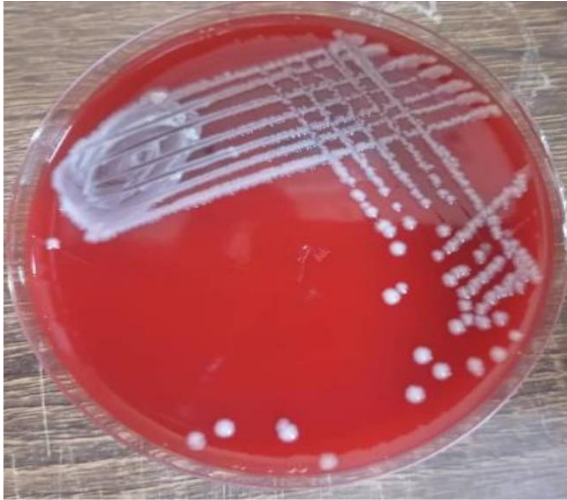

Figure 10. Growth of *Klebsiella pneumoniae* on blood agar inoculated with lung sample of a 4-month-old Russian shepherd bitch diagnosed with mixed microbial infections of *Rhizopus microsporus* and *Klebsiella pneumoniae*. A mucoid colony of *Klebsiella pneumoniae* with elevated margins after incubation at 37°C for 24 hours was observed.

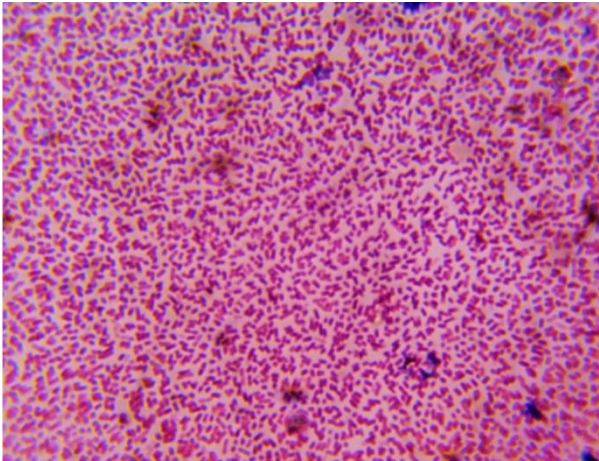

Figure 11. Microscopic morphology of *Klebsiella pneumoniae* from the lung sample of a 4-month-old Russian shepherd bitch diagnosed with mixed microbial infections of *Rhizopus microsporus* and *Klebsiella pneumoniae* cultured on blood agar for 24 hours, showing Gram-negative rod-shaped bacilli. (Gram staining, 1000×)

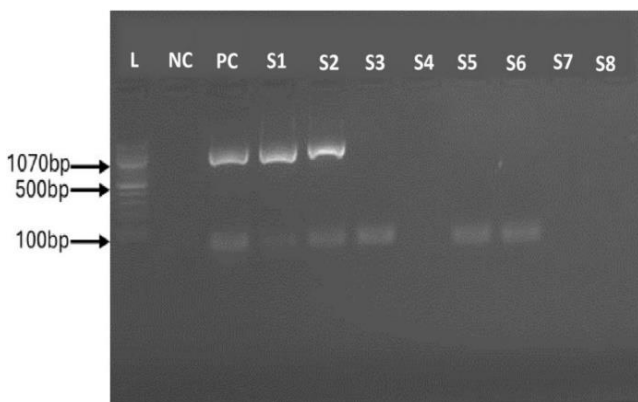

Figure 12. Gel image showing the resolution of *Klebsiella pneumoniae* DNA amplified using 16S primers. Samples 1 and 2 (S1 and 2): Positive at 1070 bp. Negative samples: S3, S4, S5, S6, S7 and S8. L: Ladder, NC: Negative control, PC: Positive control, S1-S8: Samples 1 to 8

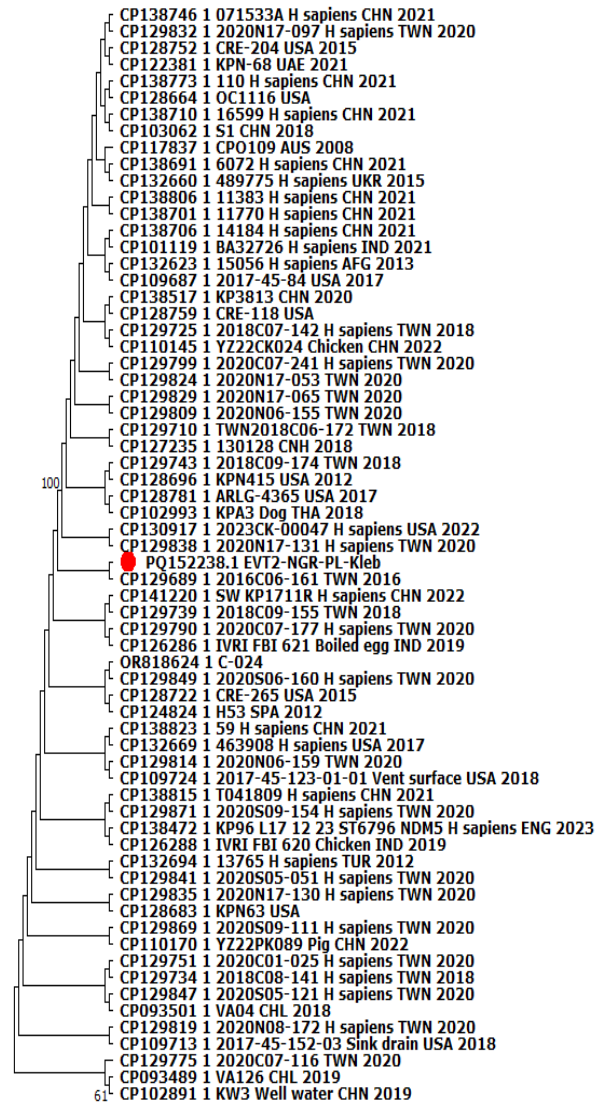

Figure 13. Phylogenetic analysis using the 16S sequence of *Klebsiella pneumoniae* PQ152238. Maximum likelihood phylogenetic tree showing the relationship between the *Klebsiella pneumoniae* isolate found in the present study and the GenBank reference strains based on the nucleotide sequences of the 1070 bp segment of their rRNA gene. The isolate reported in the present study is indicated with a solid red circle.

3.6. Histopathological findings

There was severe vascular congestion and severely thickened interalveolar septa in the lungs (Figure 14). The heart revealed markedly wavy cardiac myofibers, accompanied by severe cardiac myofiber necrosis and fragmentation, with vascular congestion (Figure 15). Severe vacuolar degeneration and vascular congestion with bridging fibrosis were observed in the liver of the affected dog (Figure 16). Figure 17 shows a section of the spleen with moderate lymphocytic depletion, while severe glomerular and renal tubular necrosis were recorded in the kidneys of the affected dog (Figure 18).

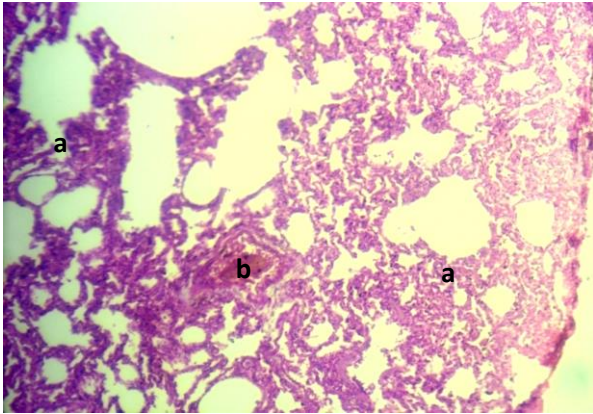

Figure 14. Lung tissue of a 4-month-old Russian shepherd bitch diagnosed with mixed microbial infections of *Rhizopus microspores* and *Klebsiella pneumoniae*. **a:** Severe vascular congestion, **b:** Severely thickened inter-alveolar septa (H&E, 100x).

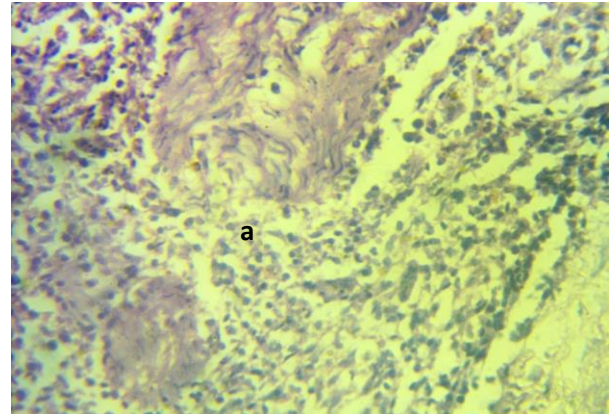

Figure 17. Spleen tissue of a 4-month-old Russian shepherd bitch diagnosed with mixed microbial infections of *Rhizopus microsporus* and *Klebsiella pneumoniae*. **a:** Moderate lymphocytic depletion (H&E, 400x)

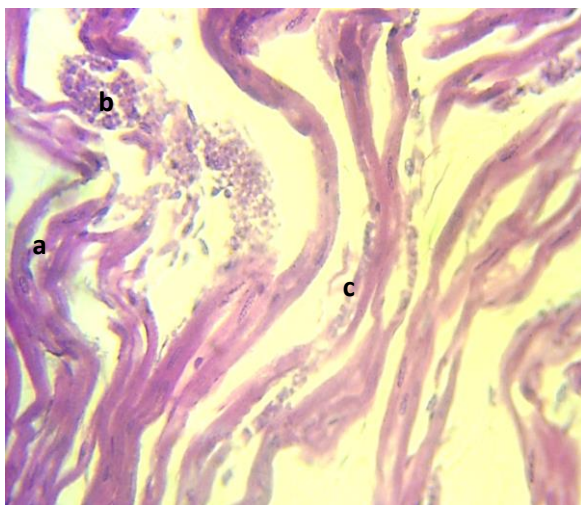

Figure 15. Heart tissue of a 4-month-old Russian shepherd bitch diagnosed with mixed microbial infections of *Rhizopus microsporus* and *Klebsiella pneumoniae*. **a:** Severely wavy cardiac myofibers, **b:** severe vascular congestion, **c:** Severe cardiac myofiber necrosis and fragmentation (H&E, 400x)

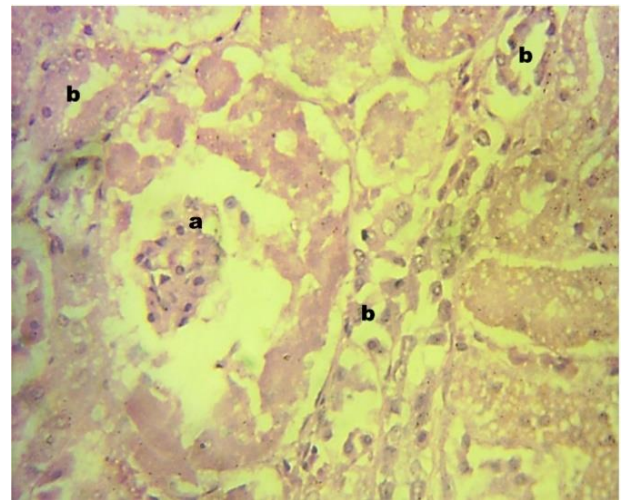

Figure 18. Kidney tissue of a 4-month-old Russian shepherd bitch diagnosed with mixed microbial infections of *Rhizopus microsporus* and *Klebsiella pneumoniae*. **a:** Severe glomerular epithelial necrosis, **b:** Tubular epithelial necrosis (H&E, 400x)

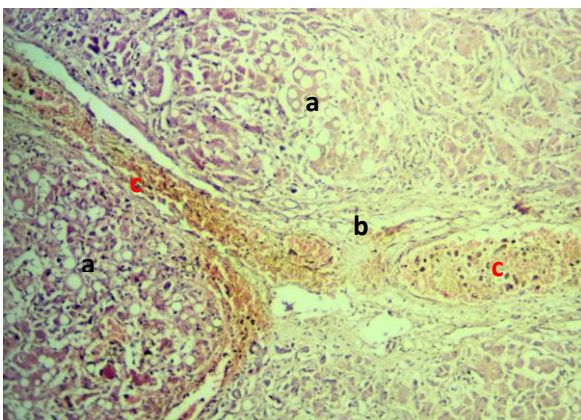

Figure 16. Liver tissue of a 4-month-old Russian shepherd bitch diagnosed with mixed microbial infections of *Rhizopus microsporus* and *Klebsiella pneumoniae*. **a:** Severe vacuolar degeneration, **b:** Bridging fibrosis, **c:** Severe vascular congestion (H&E, 100x)

4. Discussion

Aflatoxicosis as indicated by the elevated level of aflatoxin B1 in the urine sample at 10,000 ng/mL, was observed as the main factor causing toxic hepatopathy. In the present study, the hepatic damage was characterized by the presence of nodular lesions and microscopically by vacuolar degeneration, bridging fibrosis, and vascular congestion when observed under a light microscope. These findings are consistent with previous reports in dogs affected by aflatoxicosis resulting from the ingestion of contaminated commercial feed¹⁹. The reduced synthetic capacity of the liver would lead to hypoproteinaemia and decreased oncotic pressure, with transudation of oedematous fluid into the abdominal cavity, producing ascites. Aflatoxins may have contributed to the renal tubular and glomerular necrosis documented in this study, similar to the findings of Alaka et al.²²; however, renal dysfunction was not consistently observed in canine aflatoxicosis²⁵. Aflatoxin has been reported in dry dog feeds in Nigeria¹⁹ and contaminated feed could be a source of the toxin in canine aflatoxicosis^{21,22,42}. Ingesting aflatoxin could have disrupted

intestinal immunity and mucosal integrity⁴³, predisposing the dog to diseases caused by opportunistic pathogens such as *K. pneumoniae* and *R. microsporus*, findings similar to those of the present study, which attributed systemic dissemination from the intestinal microbiota. These organisms contaminate the environment and could have been associated with the dog feeds and water as sources of infection.

In the present study, leucopenia, splenomegaly, and splenic lymphocytic depletion were markers of immunosuppression and may have promoted the pathogenicity of *R. microsporus* infection in the dog. *Rhizopus microsporus* infection is rare in dogs, and this appears to be the first report of a canine case associated with fatality in Nigeria. One human case of *Rhizopus spp.* was reported in Abuja, Nigeria, although the patient was brought into the country from Togo in West Africa⁴⁴. No previous case of *R. microsporus* infection involving the liver in a dog has been reported in the literature. However, a dog having nasal mycosis was reported to have *R. oryzae* infection causing epistaxis and mucopurulent discharge⁴⁵; and two dogs were reported to suffer from *R. arrhizus* infection with systemic and gastro-hepatic lesions characterized by pyogranulomatous inflammation, cavitated hepatic nodules, vasculitis, and thrombosis⁴⁶.

In the present study, minimal cellular inflammatory exudates were observed in the liver and kidney, whereas the lung showed interstitial pneumonia, likely toxigenic due to bacterial toxins, aflatoxin, and rhizonin. The rhizonin A (mycotoxin from *R. microsporus*) was reported to cause cellular degeneration and necrosis in hepatic and renal tissues⁹, but both rhizonin A and B were reported to be highly toxic to tissues¹¹. Inflammatory responses in the liver and kidneys could have been ameliorated by reduced immunity due to neutropenia and impaired function, and by the occurrence of coagulative necrosis. There is evidence that defective phagocytic function of neutrophils is needed for the occurrence of *R. microsporus* infection⁴⁷. Chronic, high levels of aflatoxin exposure may suppress pro-inflammatory cytokine expression, reduce inflammatory cell populations and migration, and reduce cellular infiltration in affected tissues²⁸.

In dogs, *K. pneumoniae* (enterobacteria) can cause necrotizing fibrinous enteritis with intestinal haemorrhages and septicemia¹⁶. Exposure to aflatoxin would impair intestinal immunity, thereby creating an environment in which *K. pneumoniae* could cause intestinal pathology and invade the bloodstream⁴³. The bacteria in the intestine are expected to reach the liver via the enterohepatic circulation and from the liver to the lungs. The isolation of *K. pneumoniae* from lung tissue might suggest that the bacterium caused pulmonary congestion and thickening of the interalveolar interstitium, with partial collapse of the alveolar spaces, which corresponded to the histological appearance of an interstitial pneumonia¹⁸. The outer membrane vesicles of *K. pneumoniae* release active molecules that induce pro-inflammatory effects, causing lesions of interstitial pneumonia in mice¹⁷, suggesting that

Klebsiella septicaemia was the cause of the lung lesions in the present case.

This case report is unique because the causative agents associated with this fatal disease in a dog have not been previously reported in Jos, Nigeria. Exposure to aflatoxin through dog feeding is an important issue for regulatory control of feeds in the marketplace and for raising awareness among dog owners who feed their dogs homemade rations prepared from locally procured offal and/or grains from markets. Feed and water hygiene are mandatory in kennels to reduce environmental contamination and the risk of exposure to opportunistic pathogens, such as those isolated in the present case. *Klebsiella pneumoniae* can colonize the intestinal microbiota and create epidemiological risks as a zoonotic pathogen, especially when it has multiple drug resistance⁴⁸. Although the zoonotic and public health significance of *R. microsporus* may not be apparent, it is important to avoid mouldy feeds in dogs that may expose them to mycotoxicosis and mycosis.

5. Conclusion

In the present study, mixed microbial infections with *R. microsporus* and *K. pneumoniae* in an aflatoxin-exposed dog caused degenerative, necrotic, and/or inflammatory lesions in the liver, kidney, heart, lung, spleen, and intestine, leading to organ failures and death. The use of laboratory investigations using microbial culture and identification, polymerase chain reaction, and sequencing were important in achieving a definitive diagnosis. These findings suggest the need to monitor dog feeds for mycosis and dog feeding practices in the locality (Jos, Nigeria), as well as investigate the incidence of aflatoxicosis and other mycotoxicosis, along with the occurrence of drug-resistant *Klebsiella* among the cohort of dogs visiting the Jos University Veterinary Teaching Hospital.

Declarations

Acknowledgement

The authors wish to appreciate Mr. Olusola Ogunleye, Department of Veterinary Anatomy, Faculty of Veterinary Medicine, University of Jos, for his involvement in histopathology tissue processing for this study.

Authors' contributions

Emmanuel Vandi Tizhe, Pam Dachung Luka, Benshak John Audu, James Satvil Dalis, Lucius Chidiebere Imoh, Anvou Rachel Dalyop, Victoria Isioma Ifende, and Arthur Obinna Oragwa have conceptualized, collected data, performed PCR and sequencing, and written the manuscript. Asinamai Athliamai Bitrus, Ussa Delia Tizhe, Polycarp Tanko, Deborah Maigawu Buba, George Yilzem Gurumyen, Chidiebere Uchendu, and Idris Ayodeji Azeez were responsible for data collection, analysis, case management, and literature review. Charibu Hurdison Dishon and Peace Ochai helped in diagnosis, data collection, and literature review. Ikechukwu Onyebuchi Igbokwe was

responsible for conceptualization, data collection, and mentorship. All authors have contributed and confirmed the last edition of the manuscript.

Availability of data and materials

All results presented here were generated by the authors and presented for publication.

Competing interests

The authors have declared no conflict of interest.

Ethical considerations

Prior to publishing the present study, the authors reviewed all ethical challenges, including plagiarism, consent to publish, and data fabrication, falsification, and no artificial intelligence was used in conducting the present study.

Funding

The authors wish to declare that they have not received sponsorship from any individual, group, or organization for this study.

References

- Sing A. Current status, challenges, and future of animal disease diagnosis, with particular reference to infectious disease diagnostics. Model training course (MTC) on modern dairy farm management, production, reproduction, health and nutrition, ICAR-CIRB, Hisar (Haryana), India, 2017. p. 1-20.
- Stefaniak T, Houszka M, Nowaczyk R, Rouibah K, and Jawor P. Zygomycosis of the abomasum in neonatal calves during treatment of diarrhea caused by *Escherichia coli*: A case report. Med Weter. 2016; 72(4): 263-267. Available at: https://www.medycynawet.edu.pl/images/stories/pdf/pdf2016/042016/201604263267.pdf?_im-ejxs6kg9=15039942004178659616
- Seyedmousavi S, Bosco SDMG, de Hoog S, Ebel F, Elad D, Gomes RR, et al. Fungal infections in animals: A patchwork of different situations. Med Mycol. 2018; 56(1): S165-S187. DOI: [10.1093/mmy/myx104](https://doi.org/10.1093/mmy/myx104)
- Eucker J, Sezer O, Graf B, and Possinger K. Mucormycoses. Mycoses. 2001; 44(7-8): 253-260. DOI: [10.1111/j.1439-0507.2001.00656.x](https://doi.org/10.1111/j.1439-0507.2001.00656.x)
- Prabhu RM, and Patel R. Mucormycosis and entomophthoromycosis: A review of the clinical manifestations, diagnosis and treatment. Clin Microbiol Infect. 2004; 10(S1): 31-47. DOI: [10.1111/j.1470-9465.2004.00843.x](https://doi.org/10.1111/j.1470-9465.2004.00843.x)
- Ameen M, Arenas R, Martinez-Luna E, Reyes M, and Zacarias R. The emergence of mucormycosis is an important opportunistic fungal infection: Five cases presenting to a tertiary referral center for mycology. Int J Dermatol. 2007; 46(4): 380-384. DOI: [10.1111/j.1365-4632.2007.03057.x](https://doi.org/10.1111/j.1365-4632.2007.03057.x)
- Scheriach K, Partida-Martinez LP, Dahse HM, and Hertwerck C. Antimitotic rhizoxin derivatives from a cultured bacterial endosymbiont of the rice pathogenic fungus *Rhizopus microsporus*. J Am Chem Soc. 2006; 128(35): 11529-11536. DOI: [10.1021/ja062953o](https://doi.org/10.1021/ja062953o)
- Steyn PS, Tuinman AA, Van Heerden FR, van Rooyen PH, Wessels PL, and Rabie CJ. The isolation structure and absolute configuration of the mycotoxin, rhizoxin A, a novel cyclic heptapeptide containing N-methyl-3-(3-furyl) alanine, produced by *Rhizopus microsporus*. J Chem Soc Chem Commun. 1983; 1: 47-49. DOI: [10.1039/C39830000047](https://doi.org/10.1039/C39830000047)
- Wilson T, Rabie CJ, Fincham JE, Steyn PS, and Schipper MAA. Toxicity of rhizonin A, isolated from *Rhizopus microsporus*, in laboratory animals. Food Chem Toxicol. 1984; 22(4): 275-281. DOI: [10.1016/0278-6915\(84\)90006-1](https://doi.org/10.1016/0278-6915(84)90006-1)
- Chayakkulkeeree M, Ghannoum MA, and Perfect JR. Zygomycosis: The re-emerging fungal infection. Eur J Clin Microbiol Infect Dis. 2006; 25(4): 215-229. DOI: [10.1007/s10096-006-0107-1](https://doi.org/10.1007/s10096-006-0107-1)
- Jennenssen J, Nielsen KF, Houbraken J, Lyhne EK, Schnürer J, Frisvad JC, et al. Secondary metabolite and mycotoxin production by *Rhizopus microsporus* group. J Agric Food Chem. 2005; 53(5): 1833-1840. DOI: [10.1021/jf048147n](https://doi.org/10.1021/jf048147n)
- Ribeiro LC, Wanke B, da Silva M, Dias LB, Mello R, Canavarros FAPB, et al. Mucormycosis is Matto Grosso, Brazil: A case report, caused by *Rhizopus microsporus* var oligosporus and *Rhizopus microsporus* var rhizopodiformis. Mycopathol. 2012; 173(2): 187-192. DOI: [10.1007/s11046-011-9472-0](https://doi.org/10.1007/s11046-011-9472-0)
- Slaviero M, Vargas TP, Bianchi MV, Ehlers LP, Spanemberg A, Ferreiro L, et al. *Rhizopus microsporus* segmental enteritis in a cow. Med Mycol Case Rep. 2020; 28: 20-22. DOI: [10.1016/j.mmcr.2020.04.002](https://doi.org/10.1016/j.mmcr.2020.04.002)
- Abe A, Oda Y, Asano K, and Sone T. The molecular phylogeny of the genus *Rhizopus* based on rDNA sequences. Biosci Biotechnol Biochem. 2006; 70(10): 2387-2393. DOI: [10.1271/bbb.60101](https://doi.org/10.1271/bbb.60101)
- He M, Li H, Zhang Z, Jiang J, Li H, Yang W, et al. Microbiological characteristics and pathogenesis of *Klebsiella pneumoniae* isolated from Hainan black Goat. Vet Sci. 2022; 9(9): 471. DOI: [10.3390/vetsci9090471](https://doi.org/10.3390/vetsci9090471)
- Roberts DE, McClain HM, Hansen DS, Currin P, and Howerth EW. An outbreak of *Klebsiella pneumoniae* infection in does with severe enteritis and septicemia. J Vet Diagn Invest. 2000; 12(2): 168-173. DOI: [10.1177/104063870001200215](https://doi.org/10.1177/104063870001200215)
- Lee JC, Lee EJ, Lee JH, Jun SH, Choi CW, Kim SI, et al. *Klebsiella pneumoniae* secretes outer membrane vesicles that induce the innate immune response. FEMS Microbiol Lett. 2012; 331(1): 17-24. DOI: [10.1111/j.1574-6968.2012.02549.x](https://doi.org/10.1111/j.1574-6968.2012.02549.x)
- Carvalho FR, and Stevenson VB. Interstitial pneumonia and diffuse alveolar damage in domestic animals. Vet Pathol. 2022; 59(4): 586-601. DOI: [10.1177/03009858221082228](https://doi.org/10.1177/03009858221082228)
- Akinrinmade JF, and Akinrinde, AS. Aflatoxin status of some commercial dry dog foods in Ibadan, Nigeria. Afr J Biotechnol. 2016; 11(52): 11463-11467. DOI: [10.5897/AJB12.1106](https://doi.org/10.5897/AJB12.1106)
- Martínez-Martínez L, Valdivia-Flores AG, Guerrero-Barrera AL, Quezada-Tristán T, Rangel-Muñoz EJ, and Ortiz-Martínez R. Toxic effect of aflatoxins in dogs fed contaminated commercial dry feed: A review. Toxins. 2021; 13(1): 65. DOI: [10.3390/toxins13010065](https://doi.org/10.3390/toxins13010065)
- Wouters ATB, Casagrande RA, Wouters F, Wantanabe TTN, Boabaid FM, Cruz CEF, et al. An outbreak of aflatoxin poisoning in dogs associated with aflatoxin B1-contaminated maize products. J Vet Diagn Invest. 2013; 25(2): 282-287. DOI: [10.1177/1040638713477409](https://doi.org/10.1177/1040638713477409)
- Alaka OO, Olaifa OS, Fagbohun OA, Tijani MO, Jarikre TA, Ola OO, et al. Concurrent canine leptospirosis and aflatoxicosis in a kennel: A case study. Nig Vet J. 2025; 46(1): 83-96. DOI: [10.4314/nvj.v46i1.7](https://doi.org/10.4314/nvj.v46i1.7)
- Usman AA, Jarikre TA, Ogunro BN, Godspower OO, Jeremiah OT, and Emikpe BO. Incidence, associated factors and clinico-pathological changes in hepatic aflatoxicosis associated with ascites in dogs. Comp Clin Pathol. 2025. DOI: [10.1007/s00580-025-03721-7](https://doi.org/10.1007/s00580-025-03721-7)
- Bastianello SS, Nesbit JW, Williams MC, and Lange AL. Pathological findings in a natural outbreak of aflatoxicosis in dogs. Onderstepoort J Vet Res. 1987; 54(4): 635-640. Available at: <https://pubmed.ncbi.nlm.nih.gov/3444619/>
- Dereszynski DM, Center SA, Randolph JF, Brooks MB, Hadden AG, Palyada KS, et al. Clinical and clinicopathologic features of dogs that consumed foodborne hepatotoxic aflatoxins: 72 cases (2005-2006). J Am Vet Med Assoc. 2008; 232(9): 1329-1337. DOI: [10.2460/javma.232.9.1329](https://doi.org/10.2460/javma.232.9.1329)
- Bruchim Y, Segev G, Sela U, Bdoiah-Abram T, Salomon A, and Aroch I. Accidental fatal aflatoxicosis due to contaminated commercial diet in 50 dogs. Res Vet Sci. 2012; 93(1): 279-287. DOI: [10.1016/j.rvsc.2011.07.024](https://doi.org/10.1016/j.rvsc.2011.07.024)
- Saha-Turna N, Comstock SS, Gangur V, and Wu F. Effects of aflatoxin on the immune system: Evidence from human and mammalian animal research. Crit Rev Food Sci Nutr. 2024; 64(27): 9955-9973. DOI: [10.1080/10408398.2023.2219336](https://doi.org/10.1080/10408398.2023.2219336)
- Tang K, Tian J, Xu Y, Shang G, Peng X, Yue P, et al. Aflatoxin B1 exposure suppresses the migration of dendritic cells by reshaping the cytoskeleton. Int J Mol Sci. 2025; 26(4): 1725. DOI: [10.3390/ijms26041725](https://doi.org/10.3390/ijms26041725)
- Adaszek L, Lyp P, Poblocki P, Skrzypczak M, Mazurek L, and Winiarczyk S. The first case of *Babesia gibsoni* infection in a dog in Poland. Vet Med. 2018; 63(5): 225-228. DOI: [10.17221/155/2017-VETMED](https://doi.org/10.17221/155/2017-VETMED)
- Sharun K, Anjana S, Dhivahar M, Ambily VR, and Pillai UN. Diagnosis and treatment of canine leptospirosis due to serovar Bataviae- a case report.

- Comp Clin Pathol. 2019; 28: 1829-1833. DOI: [10.1007/s00580-019-02949-4](https://doi.org/10.1007/s00580-019-02949-4)
31. Shabir MZ, Ahmad A, Zahid MN, Nazir J, Nawaz M, and Akbar H, editors. Sample collection guide: A practical approach. Lahore, Pakistan: Nexus Academic Publishers; 2013. p. 1-6. Available at: <https://www.nexusacademicpublishers.com/uploads/books/20140116135637.pdf>
32. Igboke IO. Postmortem examination of carcasses. Zariya Vet. 1989; 4(2): 145-152.
33. Abomughaid MM. Isolation and identification of fungi from clinical samples of diabetic patients and studying the anti-fungal activity of some natural oils on isolated fungi. Baghdad Sci J. 2021; 18(3): Article 22. DOI: [10.21123/bsj.2021.18.3.0462](https://doi.org/10.21123/bsj.2021.18.3.0462)
34. Rawy DK, El-Mokhtar MA, Hemida SK, Askora A, and Yousef N. Isolation, characterization and identification of *Klebsiella pneumoniae* from Assiut University Hospital and sewage water in Assiut Governorate, Egypt. Assiut Univ J Botany Microbiol. 2020; 49(2): 60-76. Available at: <https://pdfs.semanticscholar.org/32ea/2598c0d80f5415d4b2c33969e04b3d2d0294.pdf>
35. Woo PCY, Leung S-Y, To KKW, Chan JFW, Ngan AHY, Cheng VCC, et al. Internal transcribed spacer region sequence heterogeneity in *Rhizopus microsporus*: Implications for molecular diagnosis in clinical microbiology laboratories. J Clin Microbiol. 2010; 48(1): 208-214. DOI: [10.1128/jcm.01750-09](https://doi.org/10.1128/jcm.01750-09)
36. Arenas NE, Polanco JC, Coronado SM, Durango CJ, and Gómez A. Design of a molecular method for subspecies specific identification of *Klebsiella pneumoniae* by using the 16S ribosomal subunit gene. Colomb Med. 2009; 40(2): 194-201. Available at: <http://www.scielo.org.co/pdf/cm/v40n2/v40n2a7.pdf>
37. Hall TA. BioEdit: A user-friendly biological sequence alignment editor and analysis program for Windows 95/98/NT. Nucleic Acids Symp Ser. 1999. 41: 95-98. Available at: <https://www.scirp.org/reference/ReferencesPapers?ReferenceID=1383440>
38. Tamura K, Stecher G, and Kumar S. MEGA11: Molecular evolutionary genetics analysis Version 11. Mol Biol Evol. 2021; 38(7): 3022-3027. DOI: [10.1093/molbev/msab120](https://doi.org/10.1093/molbev/msab120)
39. Kimura M. A simple method for estimating evolutionary rate of base substitutions through comparative studies of nucleotide sequences. J Mol Evol. 1980; 16(2): 111-120. DOI: [10.1007/BF01731581](https://doi.org/10.1007/BF01731581)
40. Baker J, Silverton RE, and Pallister CJ. Dehydration, impregnation, embedding technique and section preparation. Baker & Silverton's introduction to laboratory technology. 7th ed. Oxford, Woburn, MA: Butterworth-Heinemann; 1998. p. 199-242. Available at: <https://archive.org/details/bakersilvertonsi07edbake>
41. MSD veterinary manual. Hematology (Complete blood count) reference ranges. Rahway, NJ, USA: Merck & Co., Inc.; 2025. Available at: <https://www.msdsvetmanual.com/multimedia/table/hematology-complete-blood-count-reference-ranges>
42. Newman SJ, Smith JR, Stenske KA, Newman LB, Dunlap JR, Imerman PM, et al. Aflatoxicosis in nine dogs after exposure to contaminated commercial dog food. J Vet Diagn Invest. 2007; 19(2): 168-175. DOI: [10.1177/104063870701900205](https://doi.org/10.1177/104063870701900205)
43. Wang W, Wang Y, Yang J, Wagner KM, Hwang SH, Cheng J, et al. Aflatoxin B₁ exposure disrupts the intestinal immune function via a soluble epoxide hydrolase-mediated manner. Ecotoxicol Environ Saf. 2023; 249: 114417. DOI: [10.1016/j.ecoenv.2022.114417](https://doi.org/10.1016/j.ecoenv.2022.114417)
44. Opara NU. A rare case of pulmonary and gastrointestinal mucormycosis due to *Rhizopus* spp. in a child with chronic granulomatous disease. Infect Dis Rep. 2022; 14(4): 579-586. DOI: [10.3390/idr14040062](https://doi.org/10.3390/idr14040062)
45. Shirani D, Selk Ghaffari M, Khosravi AR, Vajhi AR, Khorami N, Zahraei Salehi T, et al. An unusual case of nasal mucormycosis caused by *Rhizopus oryzae* in a German Shepherd dog. Iran J Vet Res. 2008; 9(4): 378-380. Available at: <https://www.sid.ir/paper/575865/en>
46. Alves RC, Ferreira JS, Alves AS, Maia LA, Dutra VD, Souza AP, et al. Systemic and gastrohepatic mucormycosis in dogs. J Comp Pathol. 2020; 175(1): 90-94. DOI: [10.1016/j.jcpa.2020.01.002](https://doi.org/10.1016/j.jcpa.2020.01.002)
47. Ben-Ami R. Experimental models to study the pathogenesis and treatment of Mucormycosis. J Fungi. 2024; 10(1): 85. DOI: [10.3390/jof10010085](https://doi.org/10.3390/jof10010085)
48. Wall K, Macori G, Koolman L, Li F, and Fanning S. *Klebsiella*, a hitherto underappreciated zoonotic pathogen of importance to One Health: A short review. Zoonoses. 2023; 3(1): 38. Available at: <https://www.scienceopen.com/hosted-document?doi=10.15212/ZOONOSES-2023-0016>